Computer Aided Diagnosis (CAD4WHOKids) for WHO Primary Endpoint Pneumonia on Chest X-Ray in Children

Mahomed N, Van Ginneken B, Philipsen R, Melendez J, Moore D P, Moodley H, Sewchuran T, Madhi S A and the PERCH Study Group

INTRODUCTION

- The chest X-ray (CXR) remains the most readily available and common imaging modality for the assessment of childhood pneumonia.
- Standardization of CXR interpretation is important to allow comparison between studies.
- The number of paediatric radiologists in low income countries is limited, as are the number of paediatricians with training and expertise in standardized CXR interpretation recommended by the WHO methodology.
- Computer-aided diagnostic (CAD) approaches to the interpretation of paediatric CXR have the potential to overcome these barriers for the interpretation of CXR in children with pneumonia.

OBJECTIVES

To determine the sensitivity and specificity of CAD (CAD4WHOKids) for:

- Chest X-ray primary end-point pneumonia (CXR-PEP) vs. non CXR-PEP;
- Chest X-ray PEP vs. Other Infiltrate Only.

METHODS

- This study was nested within the cross sectional PERCH study, South African site.
- Chest X-rays were independently evaluated by 3 radiologists in South Africa using WHO standardized interpretation criteria.
- The majority consensus reading was used as the reference standard.
- The work-flow adopted for CAD in our study entailed:
- 1. Automatic lung field segmentation, followed by manual inspection and correction;
- **2. Training** Areas of CXR-PEP were manually outlined in a sub-set of training CXRs. Pixels in outlined regions were used as positive examples. Training and testing was done in 10-fold cross validation;
- **3. Feature extraction**; Pixel data was filtered with Gaussian derivatives on multiple scales, extracting texture features to classify each region;
- **4. Classification** To obtain an image score, the 95th percentile score of the pixels was used.

RESULTS

- 858 interpretable CXR: 333 with CXR-PEP, 208 with other infiltrate only and 317 were Normal based on a 3 reader consensus reading.
- Lung fields were manually outlined in 25% (n=214) of randomly selected CXRs.
- Automatic lung field segmentation was used
- On manual inspection, lung fields had to be manually outlined in 37% (237/644) of the CXR with CXR-PEP.

FIGURE 2. ROC curve for using computer aided diagnosis (CAD) to differentiate CXR-PEP vs non CXR-PEP*

479

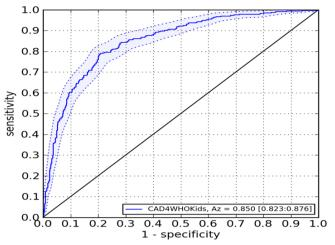

For CXR-PEP vs non CXR-PEP, from 858 chest X-rays where 333 had CXR-PEP, CAD4WHOKids had a sensitivity of 76%, specificity of 80%, and **area under the ROC curve of 0.850** (95% CI 0.823-0.876)

*Non CXR-PEP: includes chest X-rays with OI only and normal chest X-rays

FIGURE 3. ROC curve for using computer aided diagnosis (CAD) to differentiate CXR-PEP vs. OI only

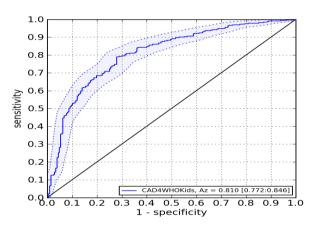

For CXR-PEP vs other infiltrate only, where normal chest X-rays were excluded, from the 541 chest X-rays CAD4WHOKids had a sensitivity of 77%, specificity of 73%, and **area under the ROC curve of 0.810** (95% CI 0.772-0.846)

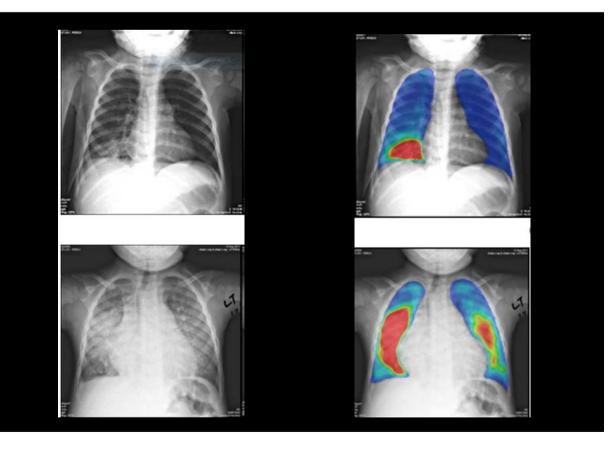

Figure 1: To visualise the working of the texture system, for each image a colour heat map was generated with red representing high likelihood of being abnormal, yellow intermediate, green low, and blue very low. The 2 examples represented here demonstrate good correlation between CAD4WHOKids colour heat map and the areas of CXR-PEP on the test images.



LIMITATIONS

- JPG format chest X-rays used, results in loss of image information in the reduction to 8 bit (256) gray values.
- Dicom data cold have provided better resolution.
- Lung fields were manually corrected in 37% (237/644) of the chest X-rays with CXR-PEP.
- Need for improvement of automatic lung field segmentation.

CONCLUSIONS

- CAD4WHOKids texture analysis is promising for identifying WHO CXR-PEP in children and differentiating from other infiltrate and normal chest X-rays.
- Further multicentre studies with larger sample sizes are required for optimization of automatic lung fields segmentation, validation of the CAD4WHOKids software, and subsequent use in clinical studies.

References

Pitcher RD, Lombard C, Cotton MF, et al. Clinical and immunological correlates of chest X-ray abnormalities in HIV-infected South African children with limited access to anti-retroviral therapy. Pediatr Pulmonol. 2013 Aug 22.
Key NK, Araujo-Neto CA, Cardoso M, et al. Characteristics of radiographically diagnosed pneumonia in under-5 children in Salvador, Brazil. Indian Pediatr. 2011 Nov 11;48(11):873-7.
Ferrero F, Nascimento-Carvalho CM, Cardoso MR, et al. Radiographic findings among children hospitalized with severe community-acquired pneumonia. Pediatr Pulmonol. 2010 Oct;45(10):1009
Cherian T, Mulholland EK, Carlin JB, et al. Standardized interpretation of paediatric chest radiographs for the diagnosis of pneumonia in epidemiological studies. Bull World Health Organ. 2005 May;83(5):353-9.
Sarria E, Fischer GB, Lima JA, et al. [Interobserver agreement in the radiological diagnosis of lower respiratory tract infections in children]. J Pediatr (Rio J). 2003 Nov-Dec;79(6):497-503.
Albaum MN, Hill LC, Murphy M, et al. Interobserver reliability of the chest radiograph incommunity-acquired pneumonia. PORT Investigators. Chest. 1996 Aug;110(2):343-50.
Hansen J, Black S, Shinefield H, et al. Effectiveness of heptavalent pneumococcal conjugate vaccine in children younger than 5 years of age for prevention of pneumonia: updated analysis using World Health Organization standardized interpretation of chest radiographs. Pediatr Infect Di J. 2006 Sep;25(9):779-81

Funding

PERCH was supported by grant 48968 from The Bill & Melinda Gates Foundation to the International Vaccine Access Center, Department of International Health, Johns Hopkins Bloomberg School of Public Health.